



陽靈萬新解體

天真樓翻刻

芝蘭堂一集

千鍾房發行

中華中端

外形部分篇圖

背面



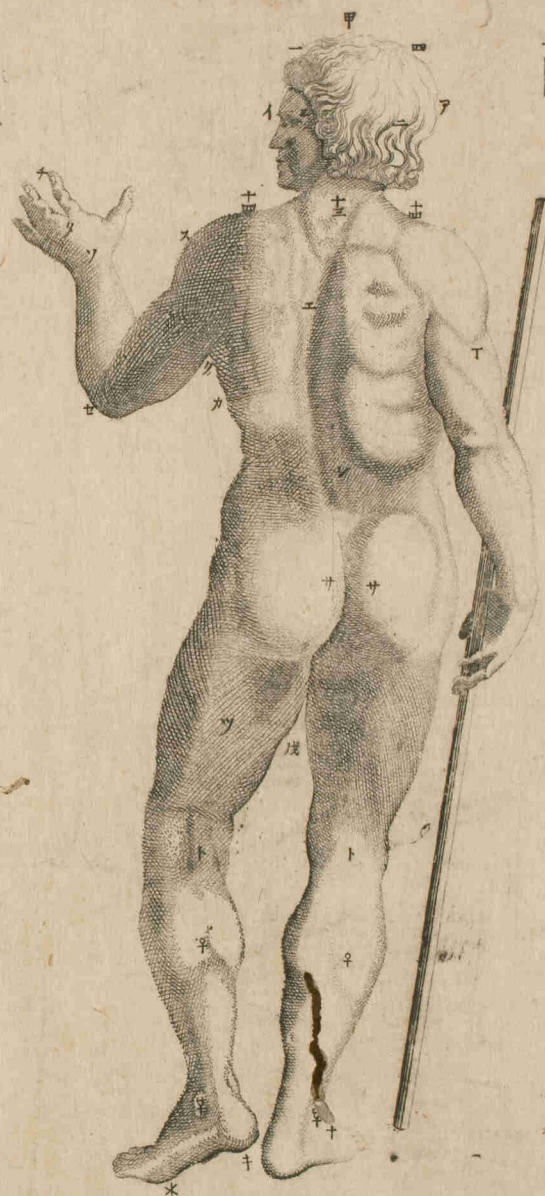

腹面



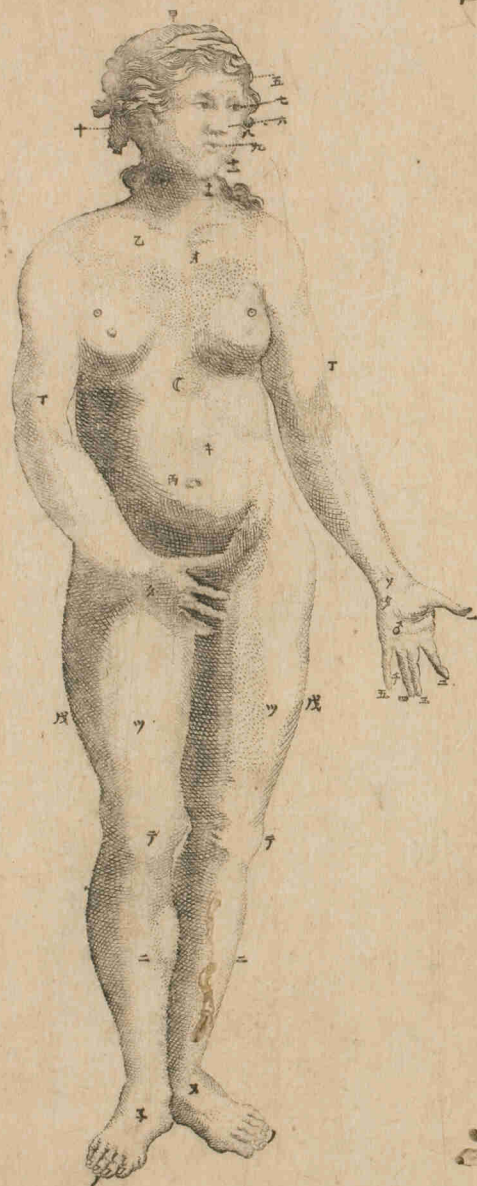

身體元質篇圖

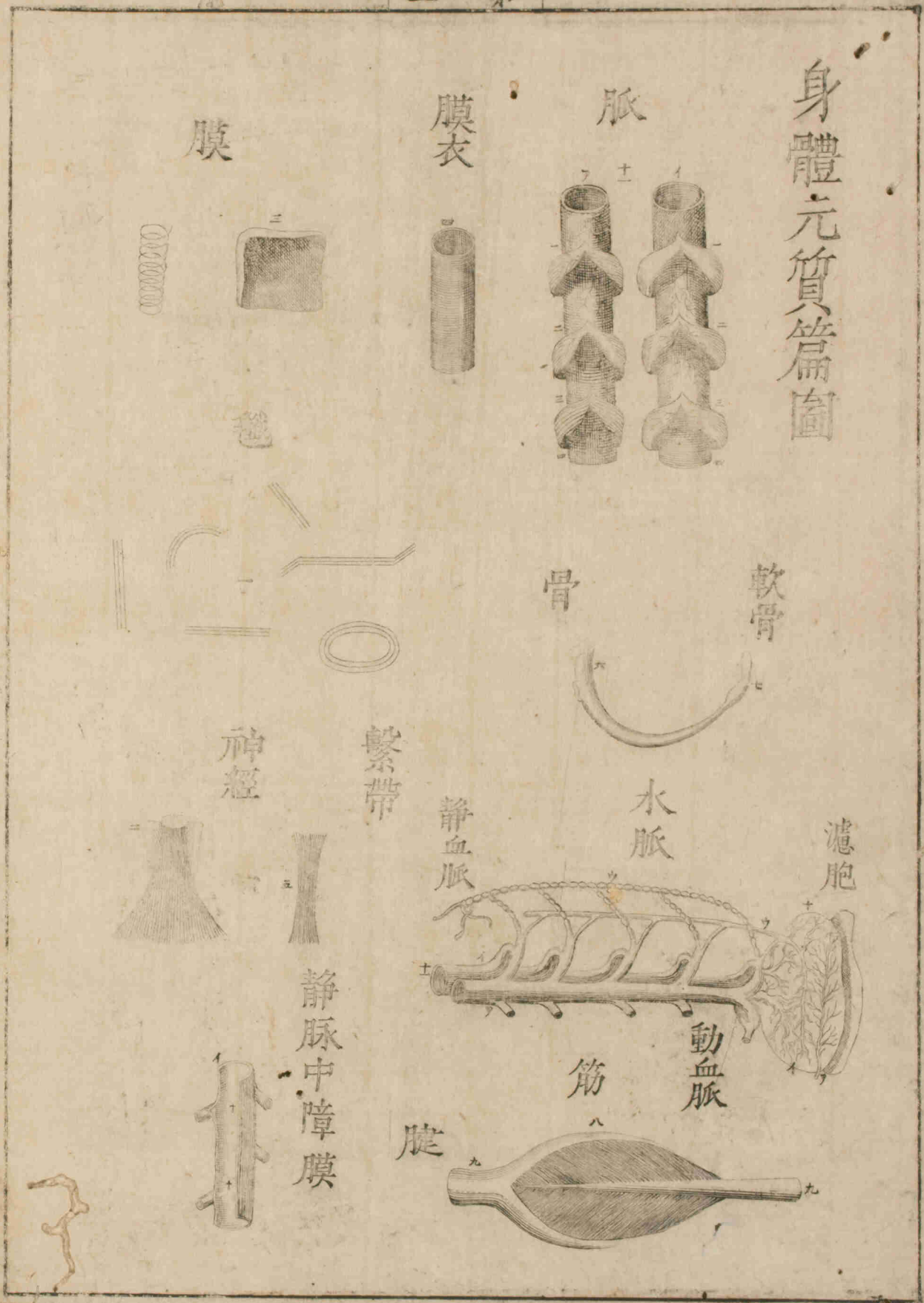

骨骸總括篇圖

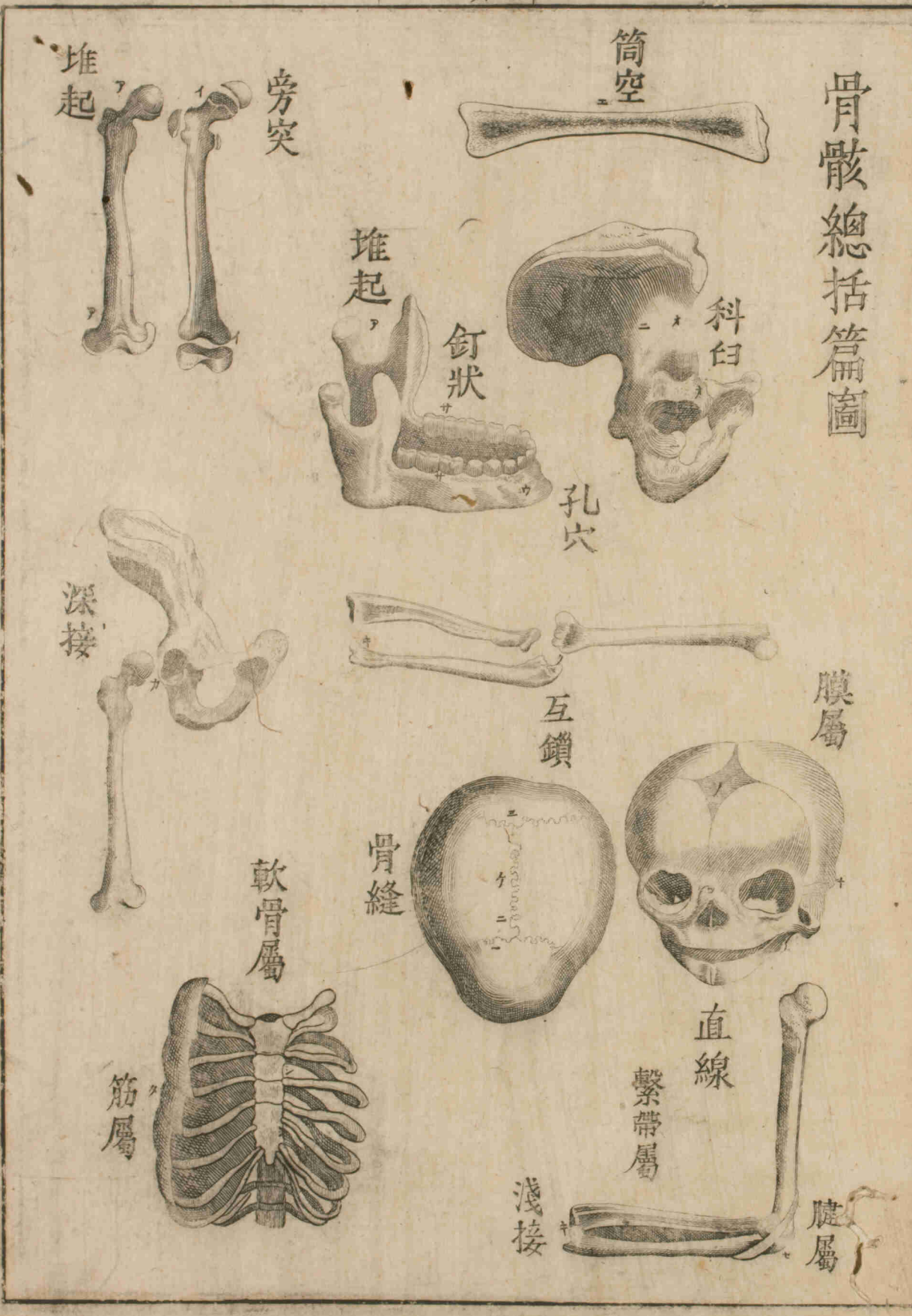

諸骨區別篇圖

頭顱



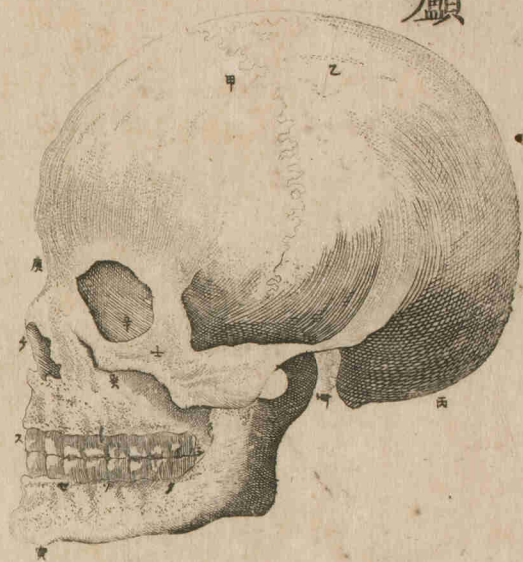

頭骨縫



聽骨本形

齒牙



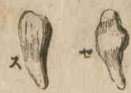

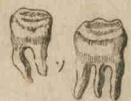

舌骨



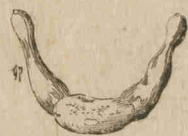

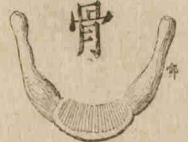

聽骨連續



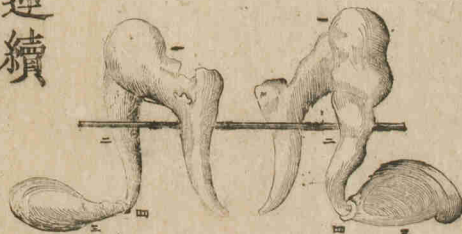

全骸側面



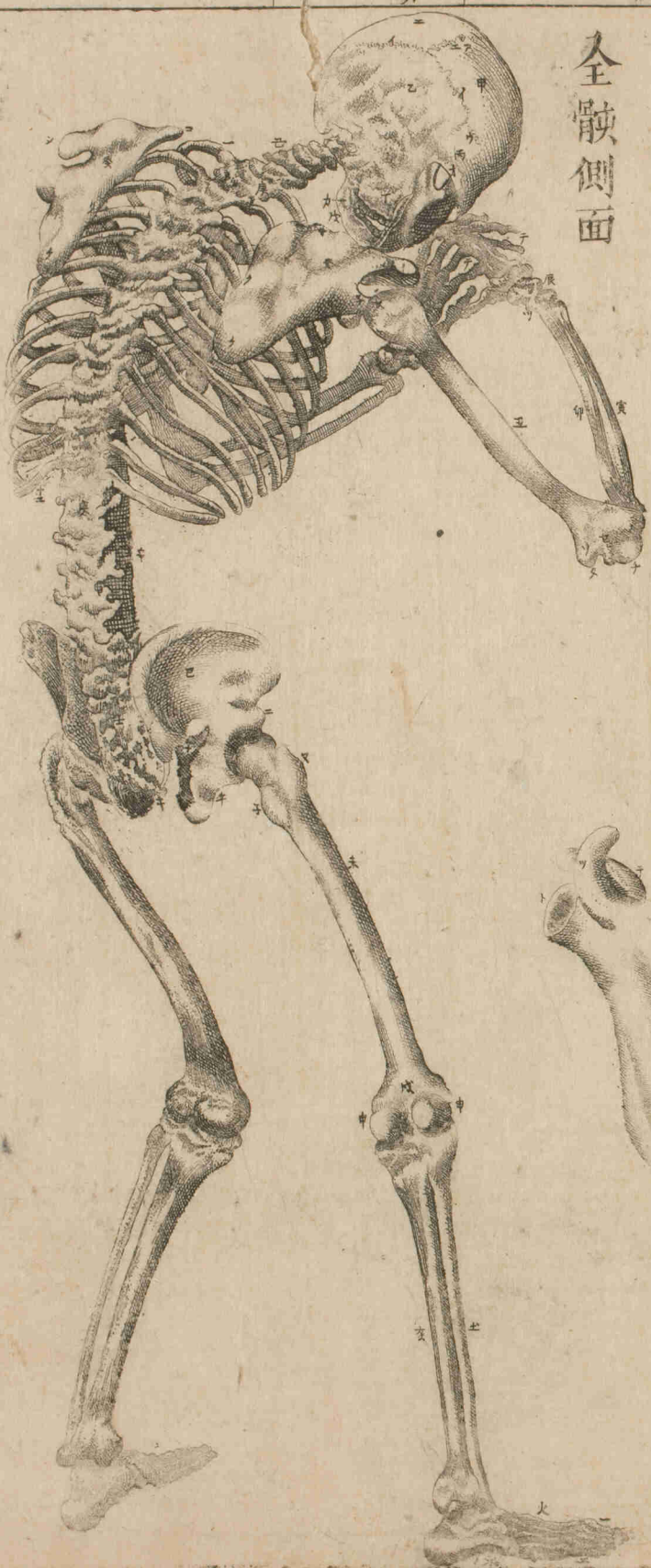

肩胛



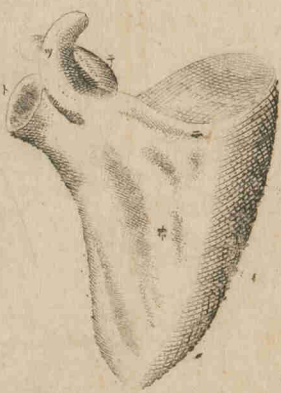

殘
第二圖

殘第一圖

全骸前面

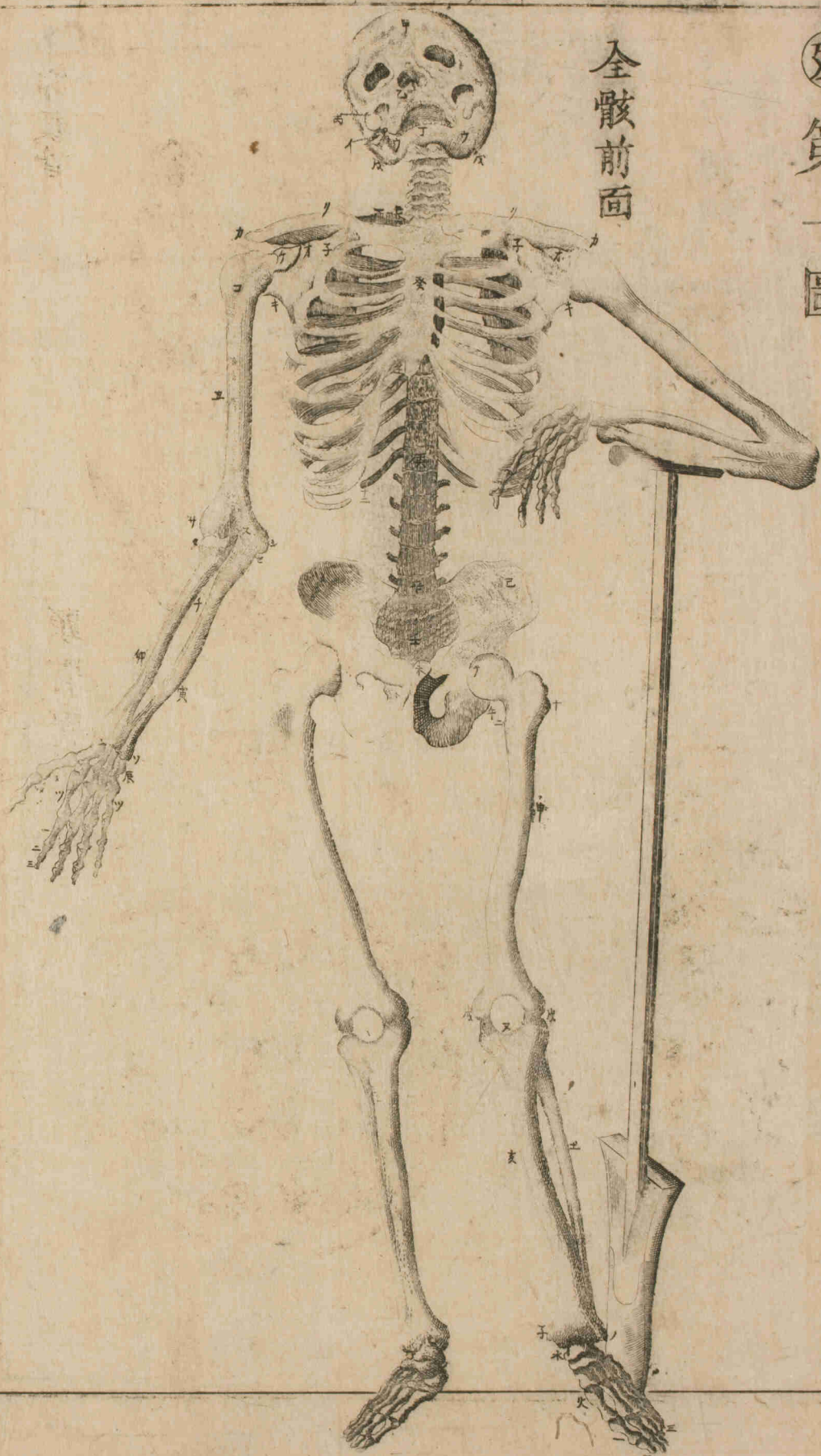

第七

仰頭骨



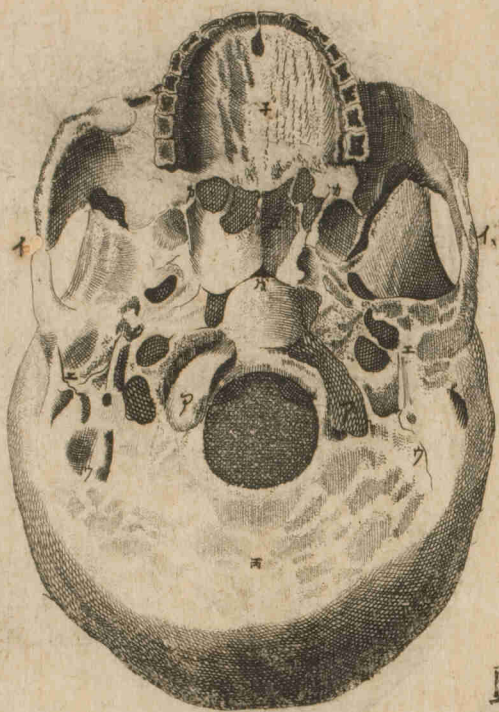

頭骨中斷



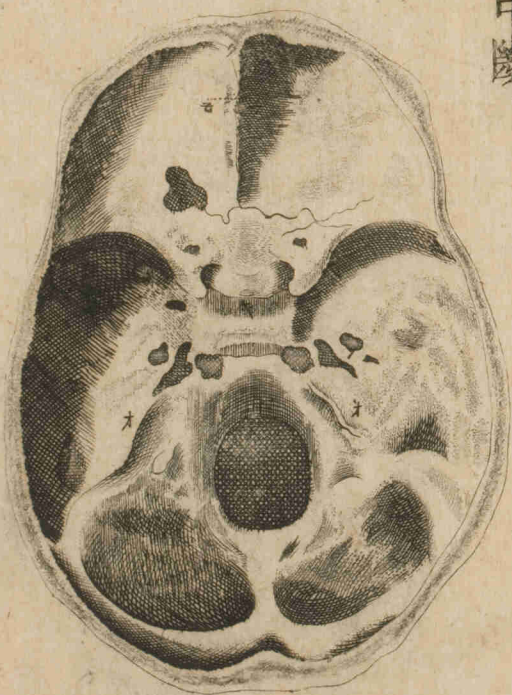

脊椎全形

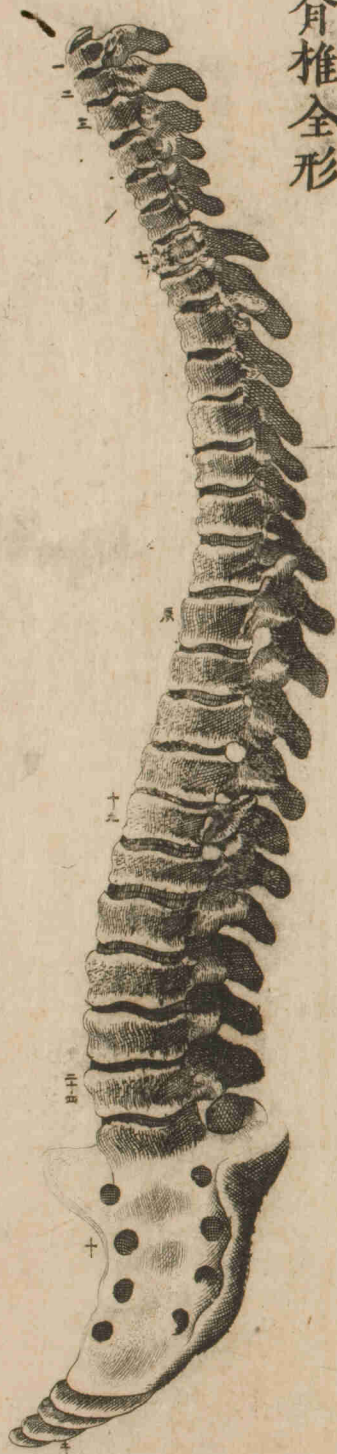

第八

分項背二椎

殘第三圖

山

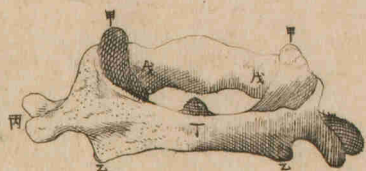

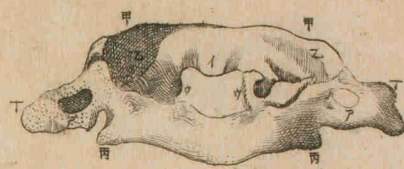

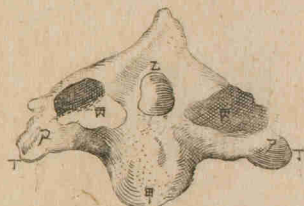

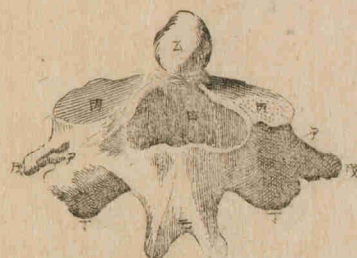

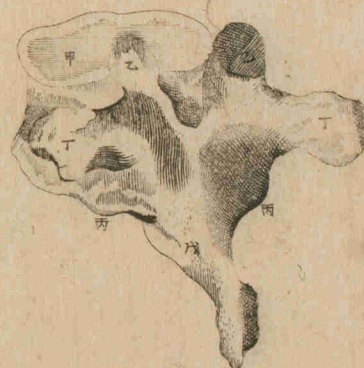

項椎背面



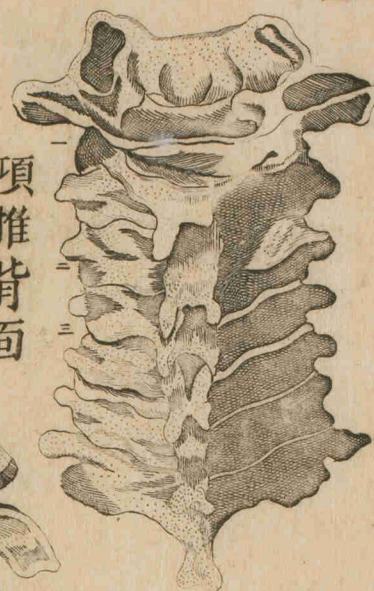

山

項椎側面



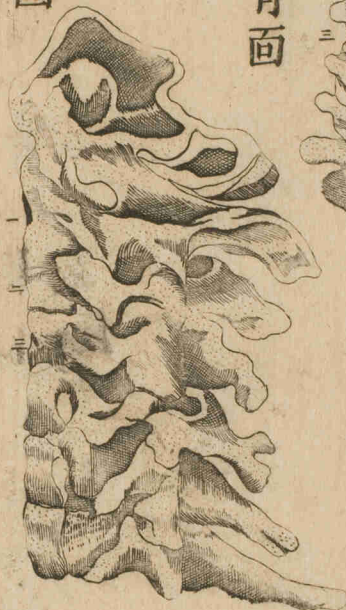

骶骨

山

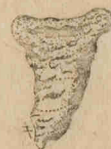

薦骨

山



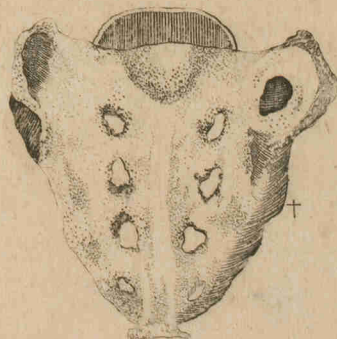

骨盆全圖

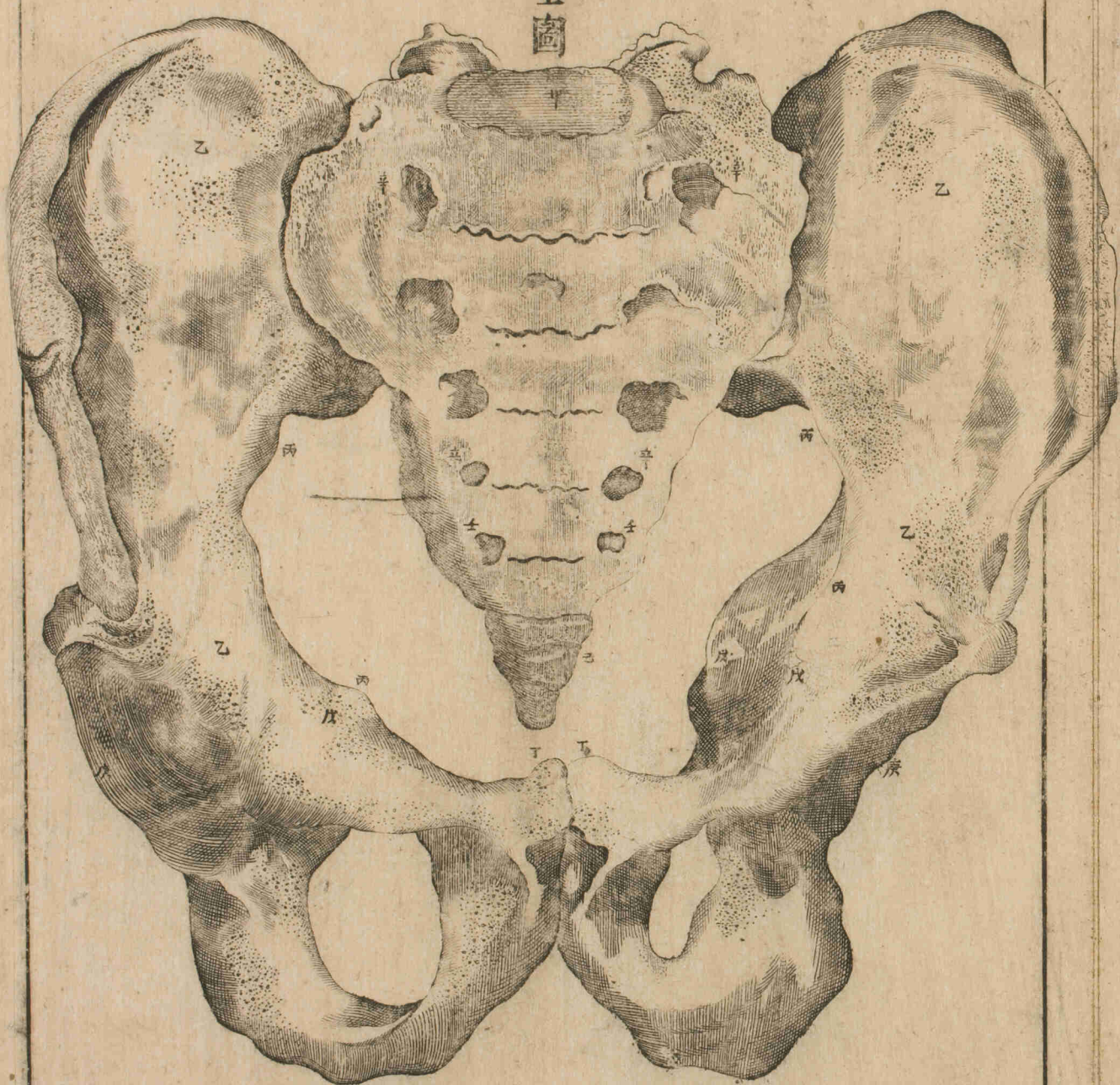

金



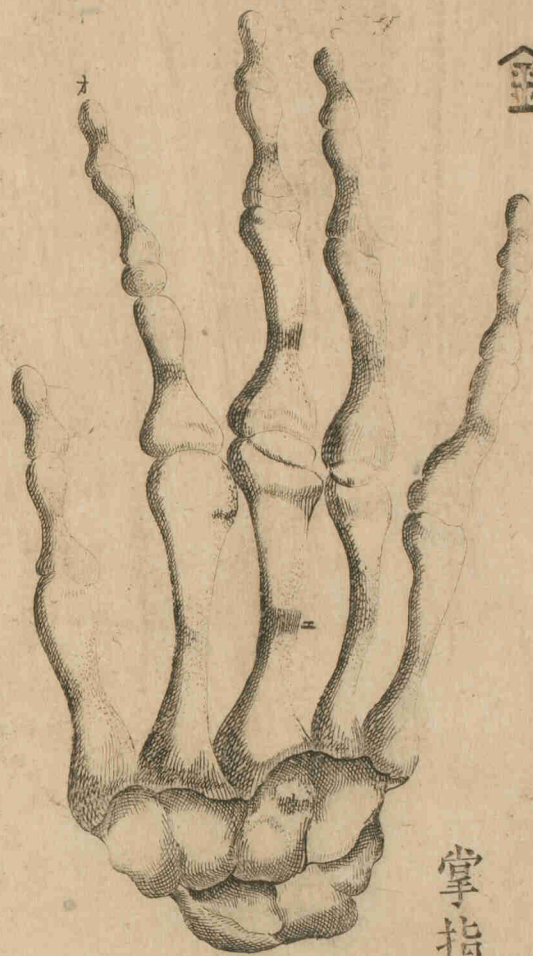

掌指骨

凡



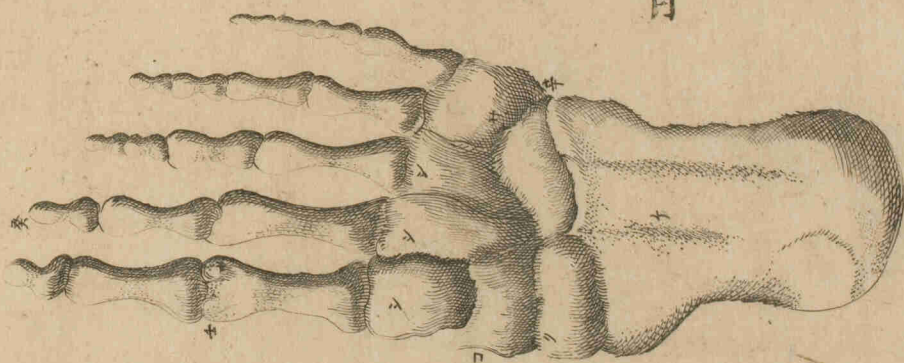

頭骨並總被篇圖

剖分總被

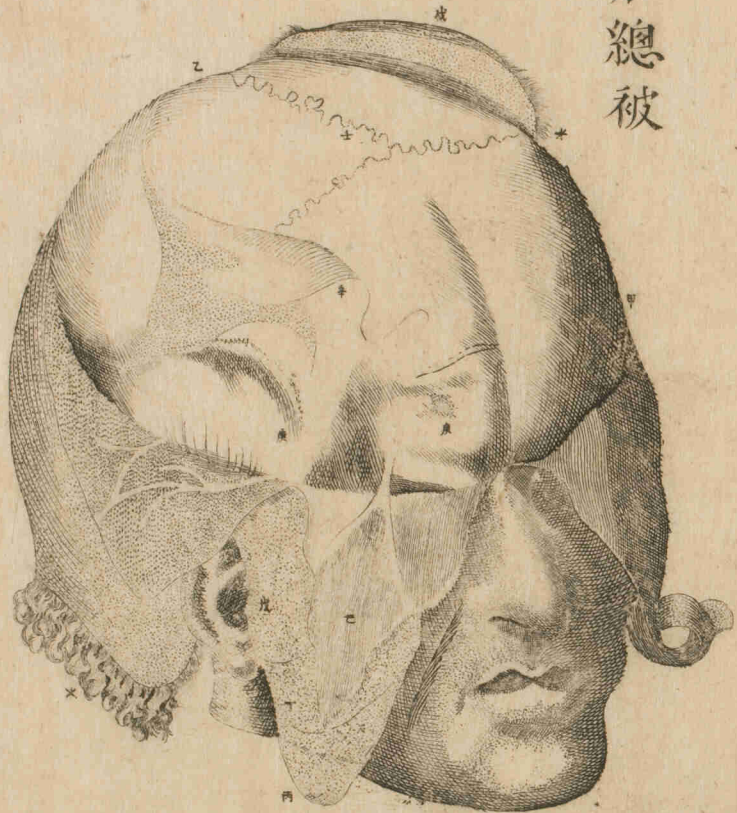

以顯微鏡視髮



口篇圖

仰頭示口內



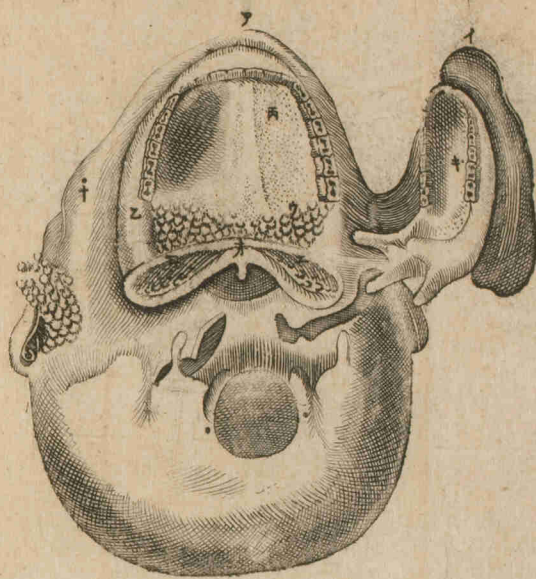

示唾管

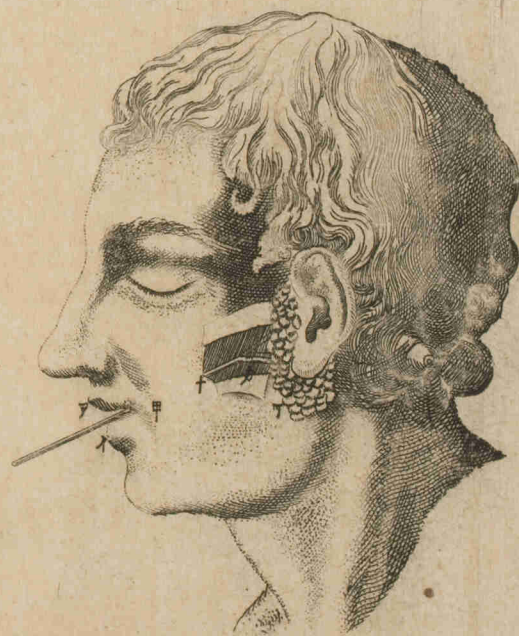

腦及神經篇圖

揭鎌管視腦罅

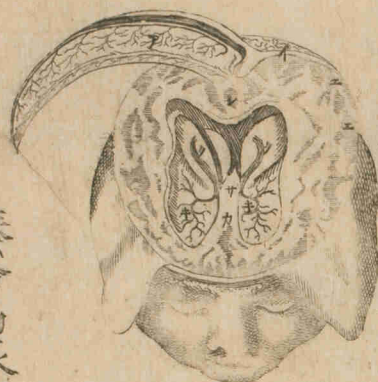

湊會四脉管



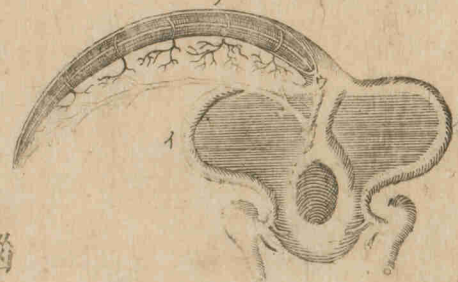

腦表面

腦裏面



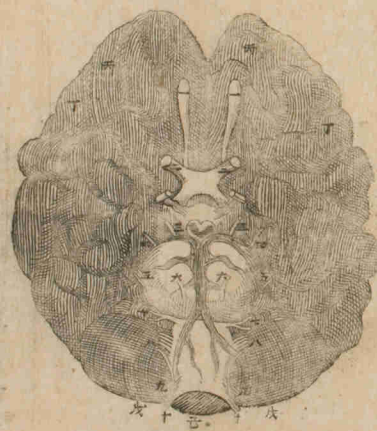

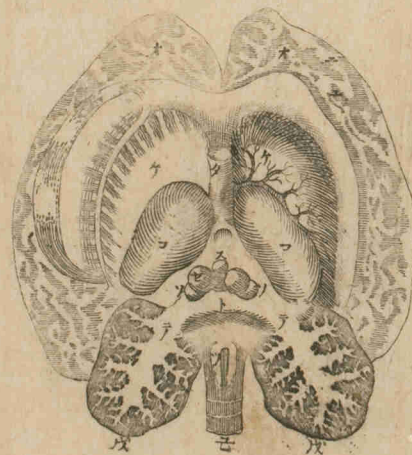

示神經從腦下脊髓

剝二腦膜視其上面



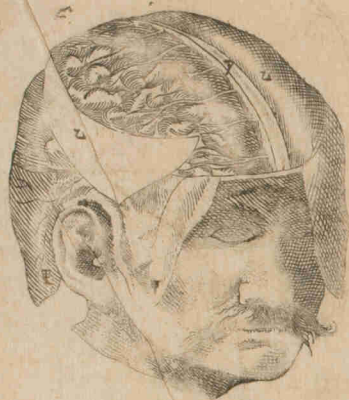

五

所起於脊髓之神經



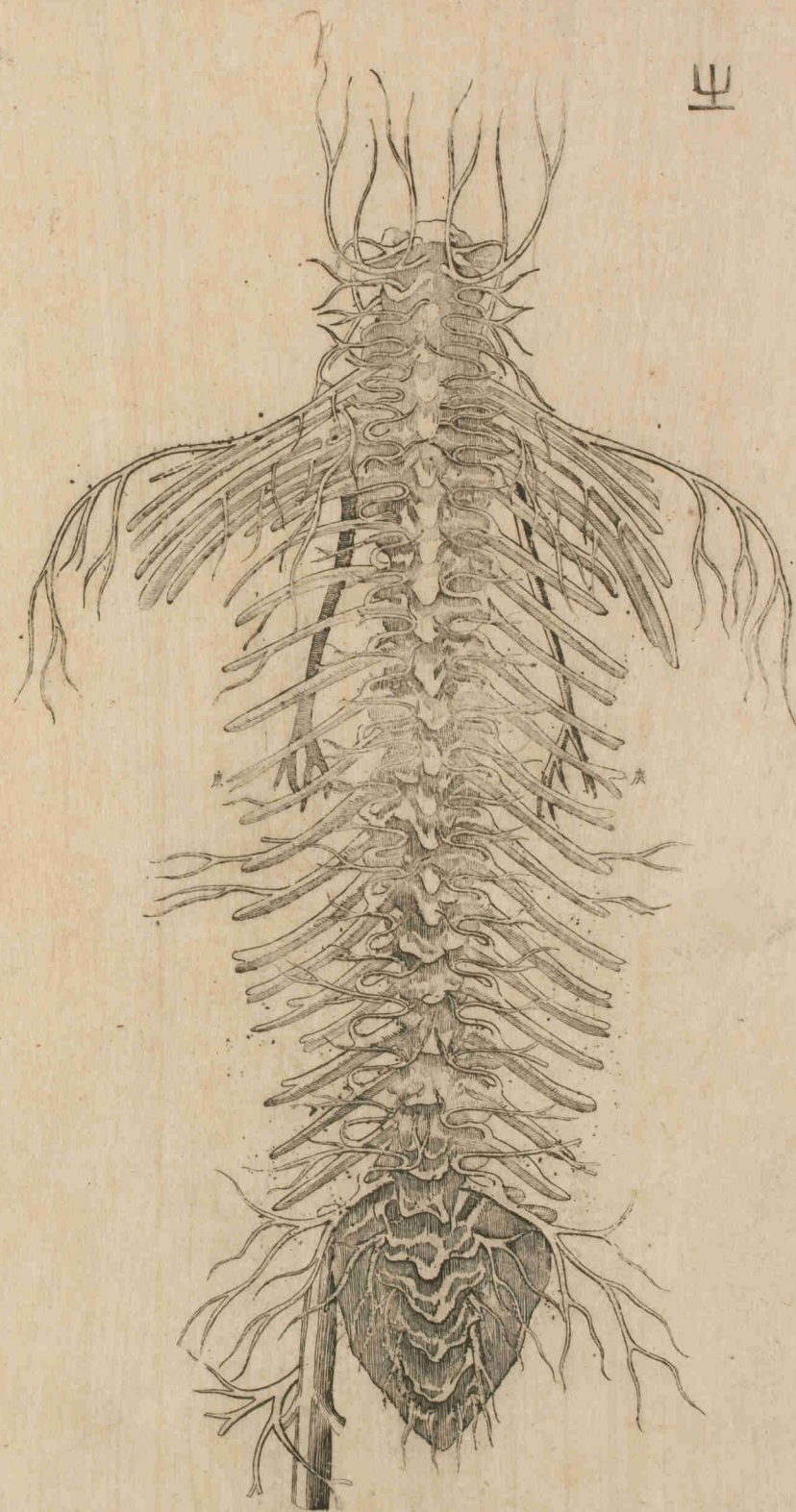

歐

神經全圖





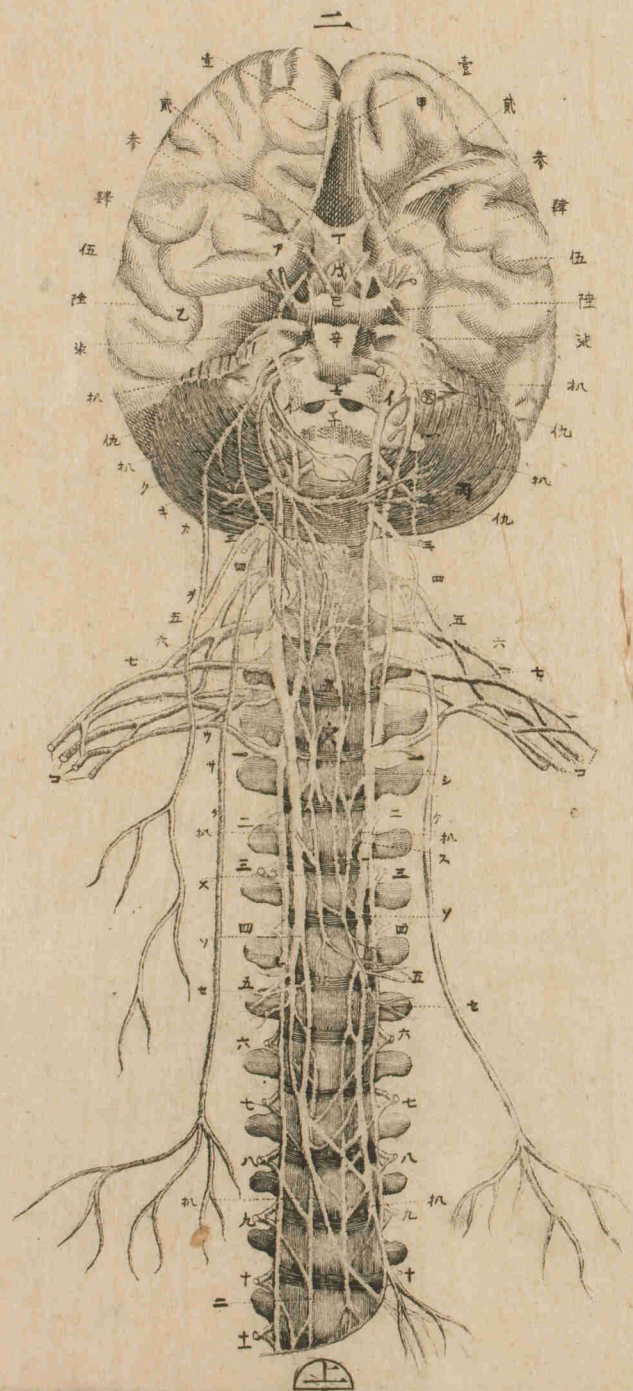

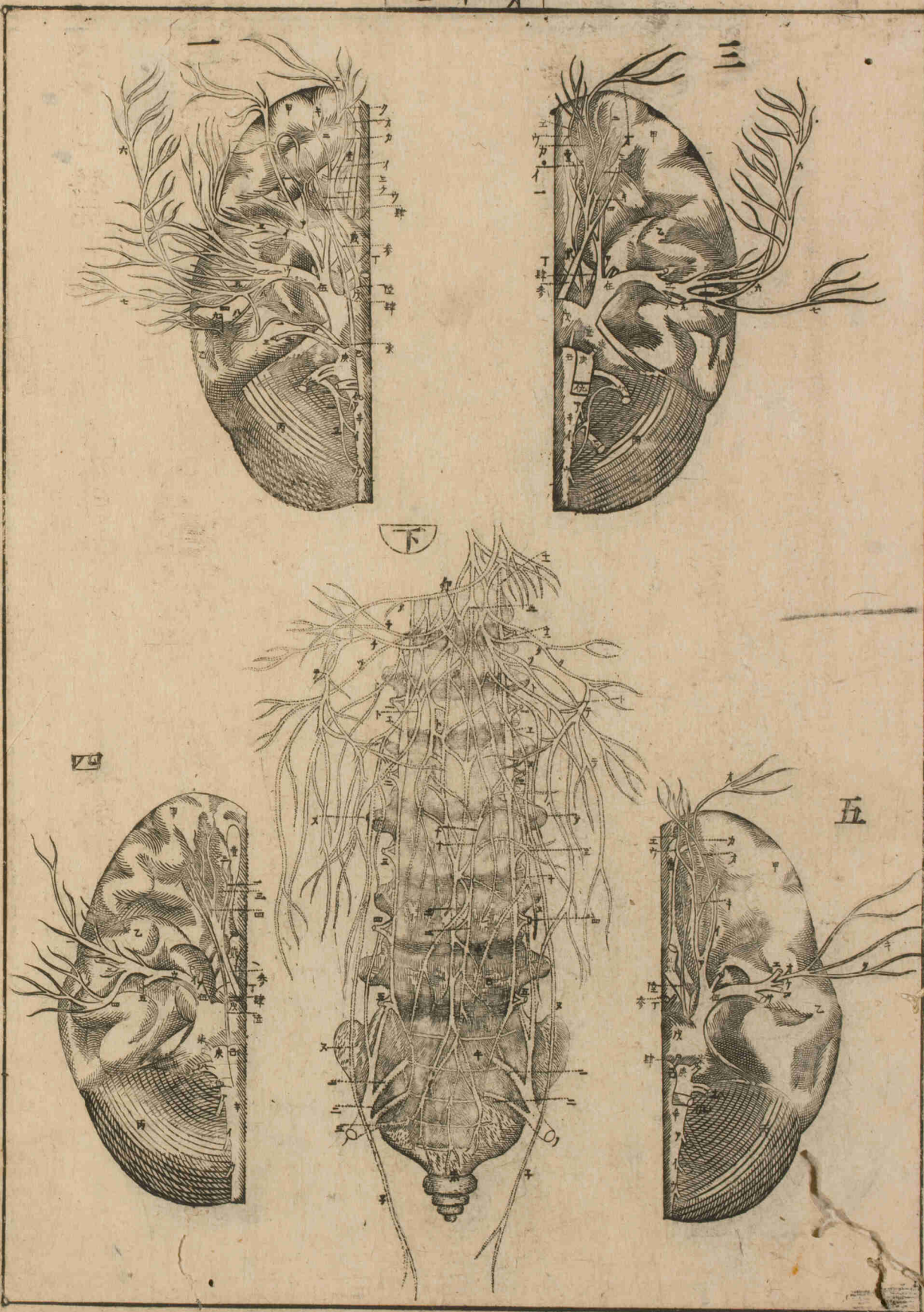

眼目篇圖

眼目內景

眼球諸液

示驗筋

眼膜內面圖

眼目諸膜

六筋及鑒神經

眼及淚囊淚管

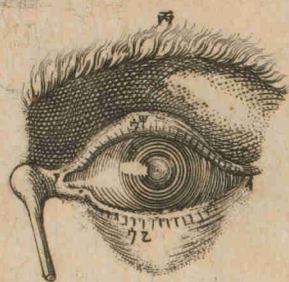

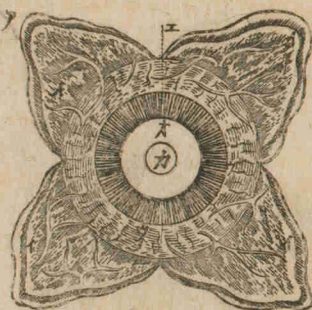

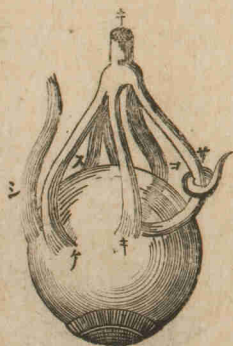

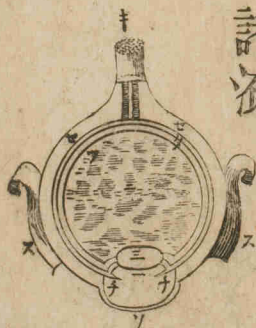

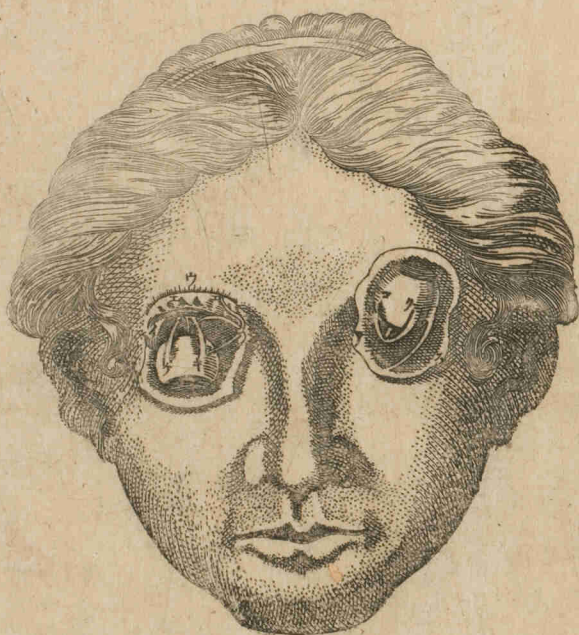

耳篇圖

耳底全形



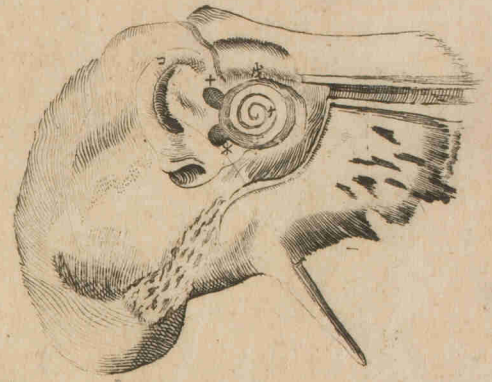

聽骨隔膜懸



斷諸管視其竅



外部全形



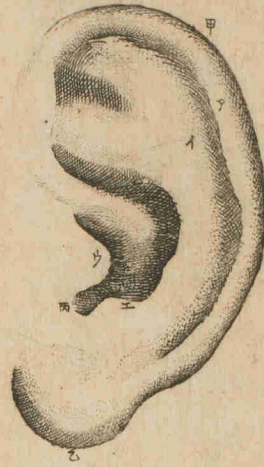

聽骨懸膜後



視耳底膜後



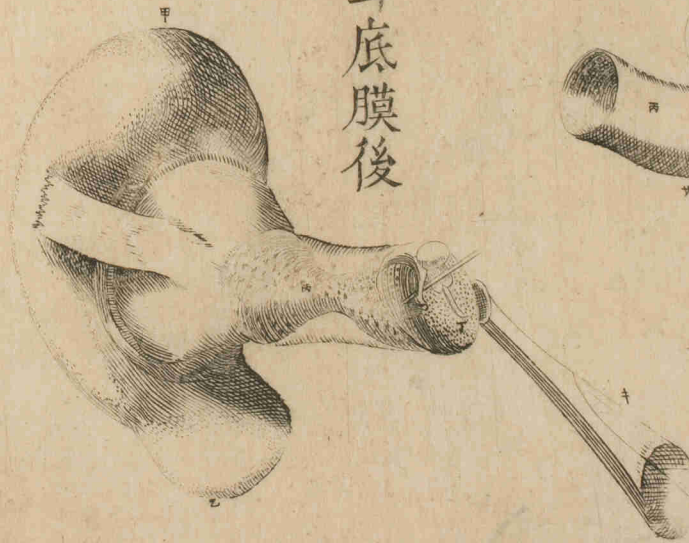

鼻篇圖

正面



軟骨連續



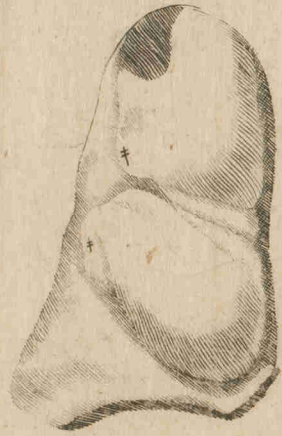

視諸骨及澳膜



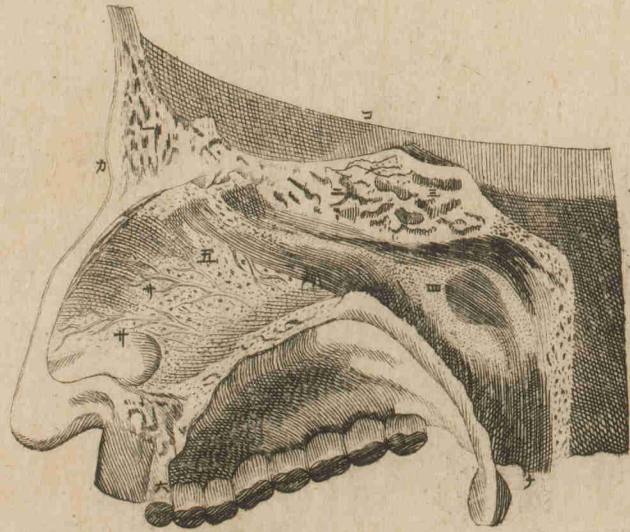

側面



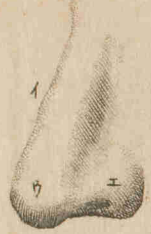

舌篇圖



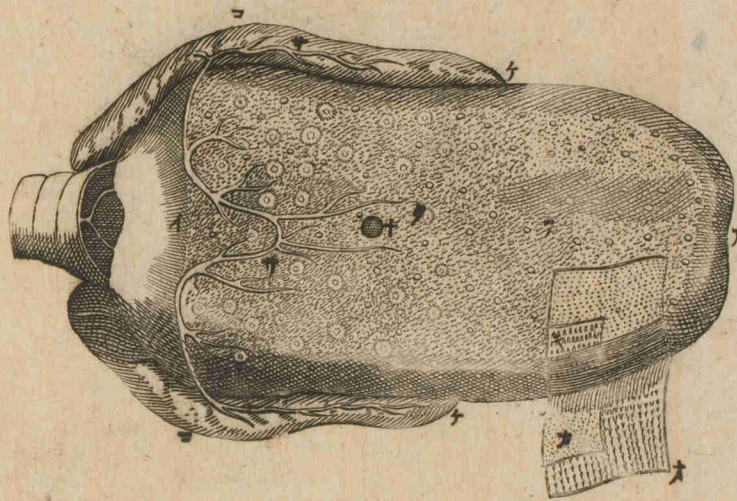

諸膜濾胞及唾管



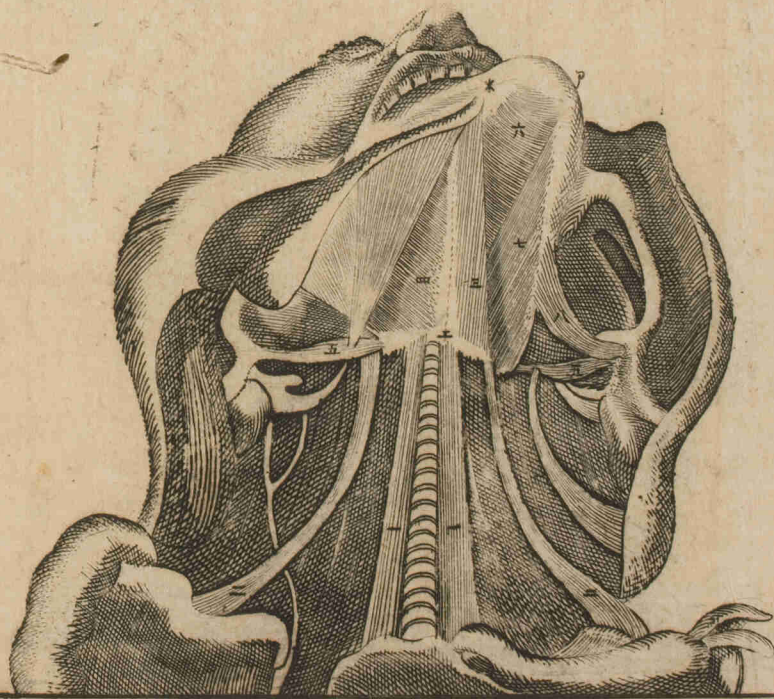

舌骨及諸筋

胸篇圖

乳房內景



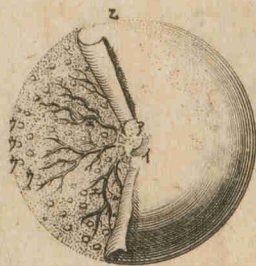

歇 昂全圖



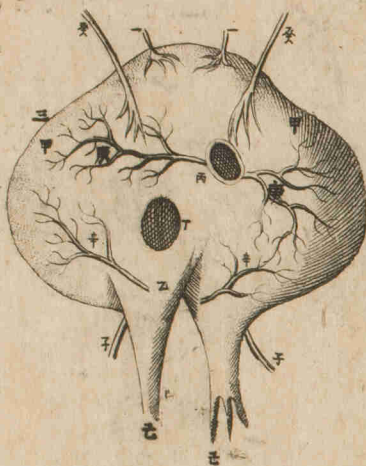

膈胸內景



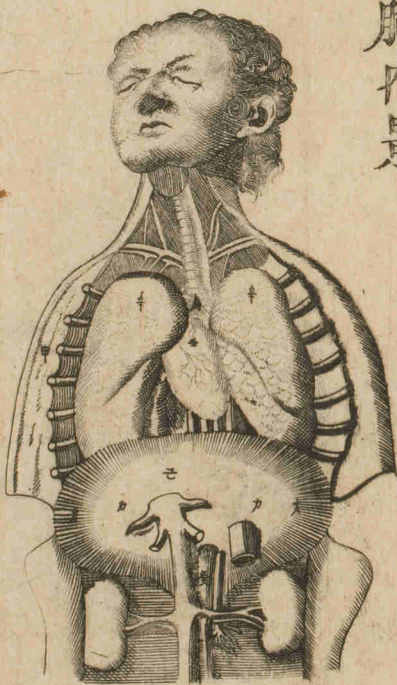

披胸肋骨視其內

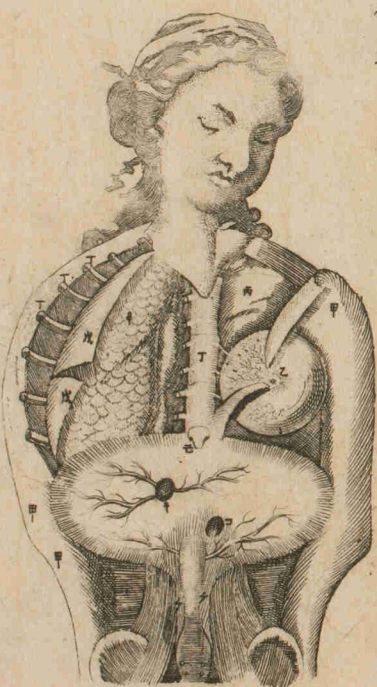

肺篇圖

氣管側面



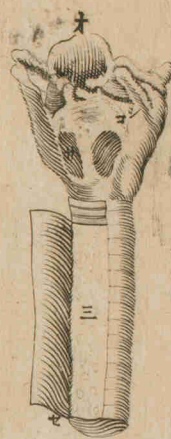

前面



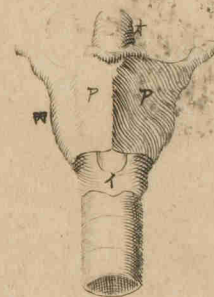

後面



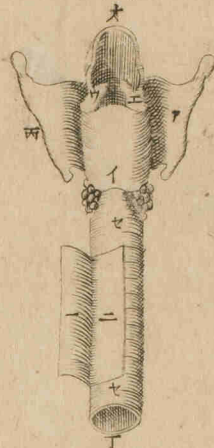

全形



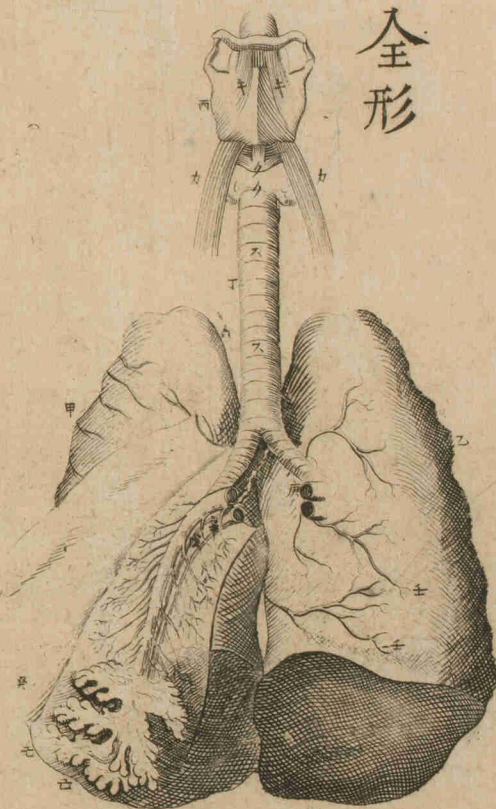

火



肺管小囊張為葡萄穗之狀

心篇圖

四脈管及心囊



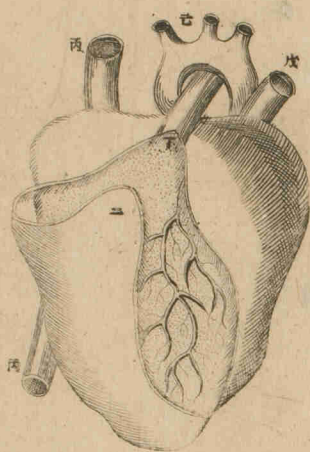

斜心囊視冠脈



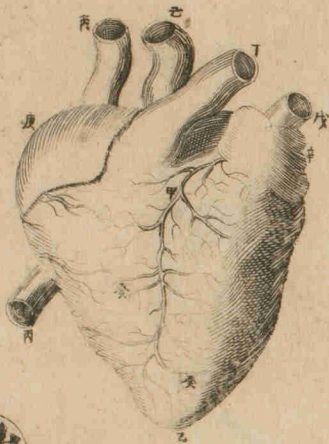

全形

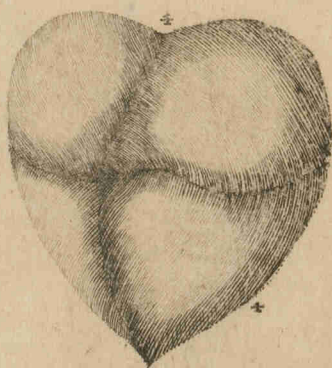

心障膜

勃

豎剖心視兩室



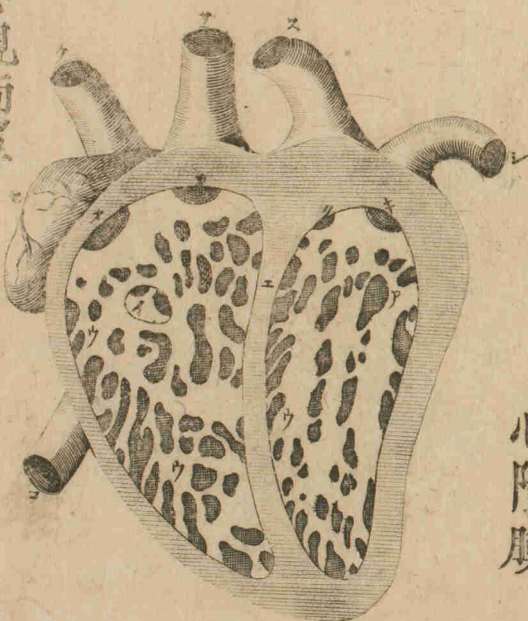

動血脉
靜血脉
篇圖



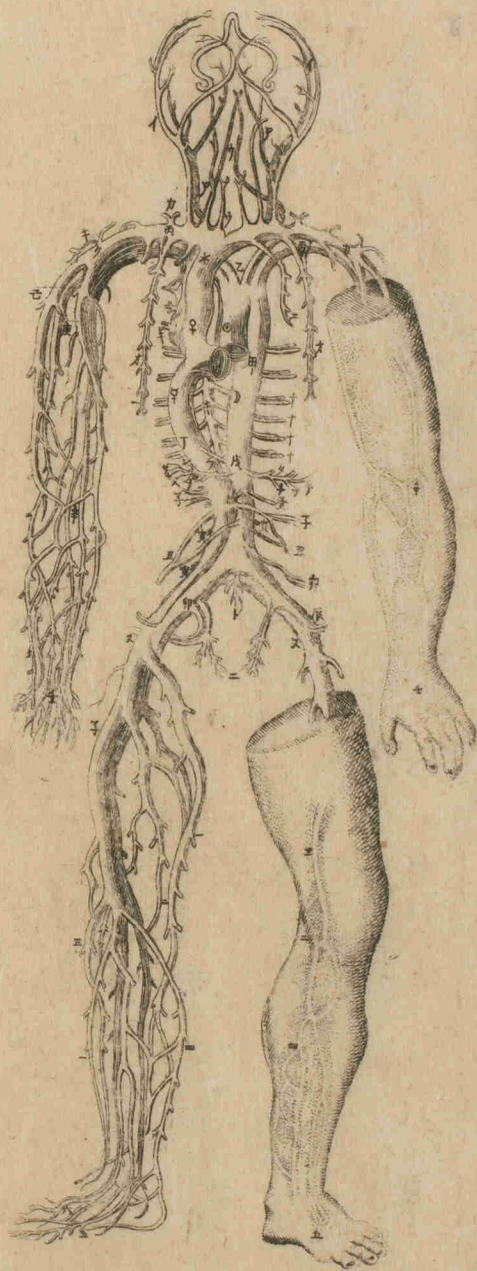

歇
動血脉
幹支全圖



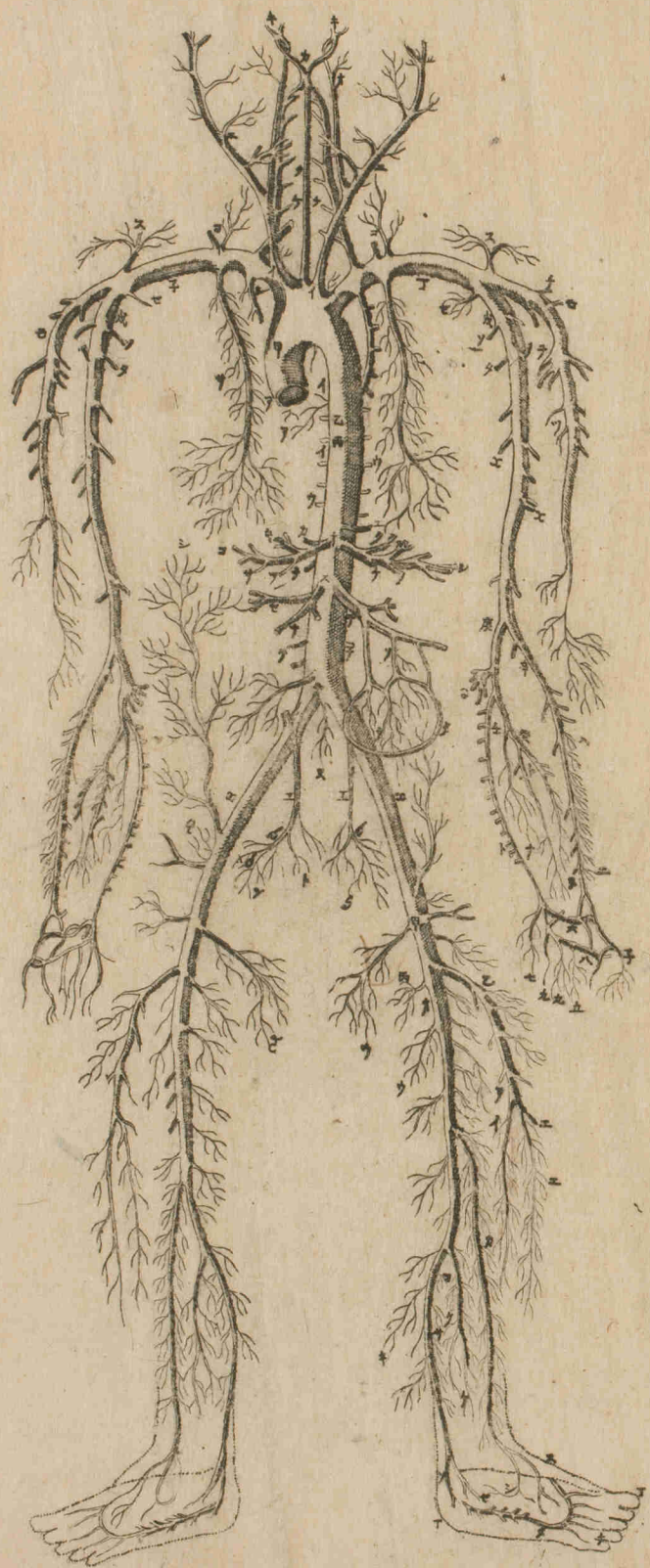

歇靜血脉幹支全圖



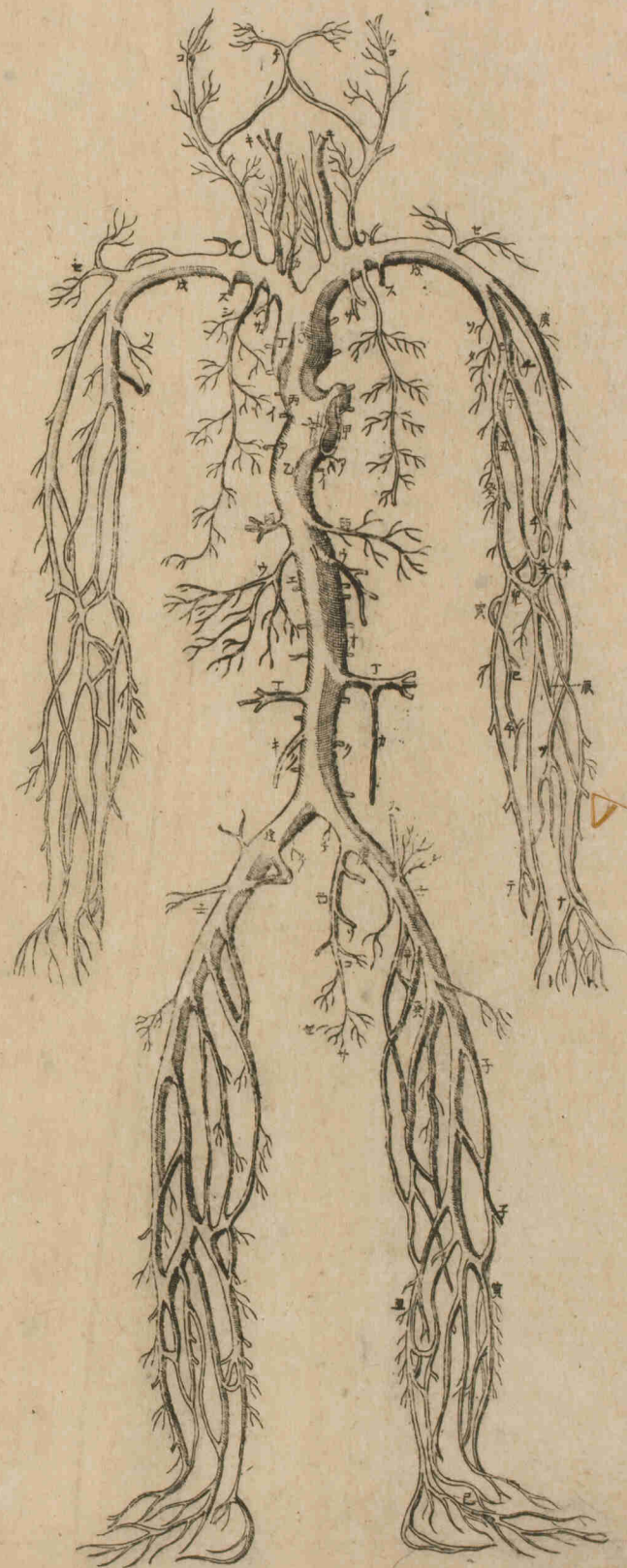

門脉篇圖



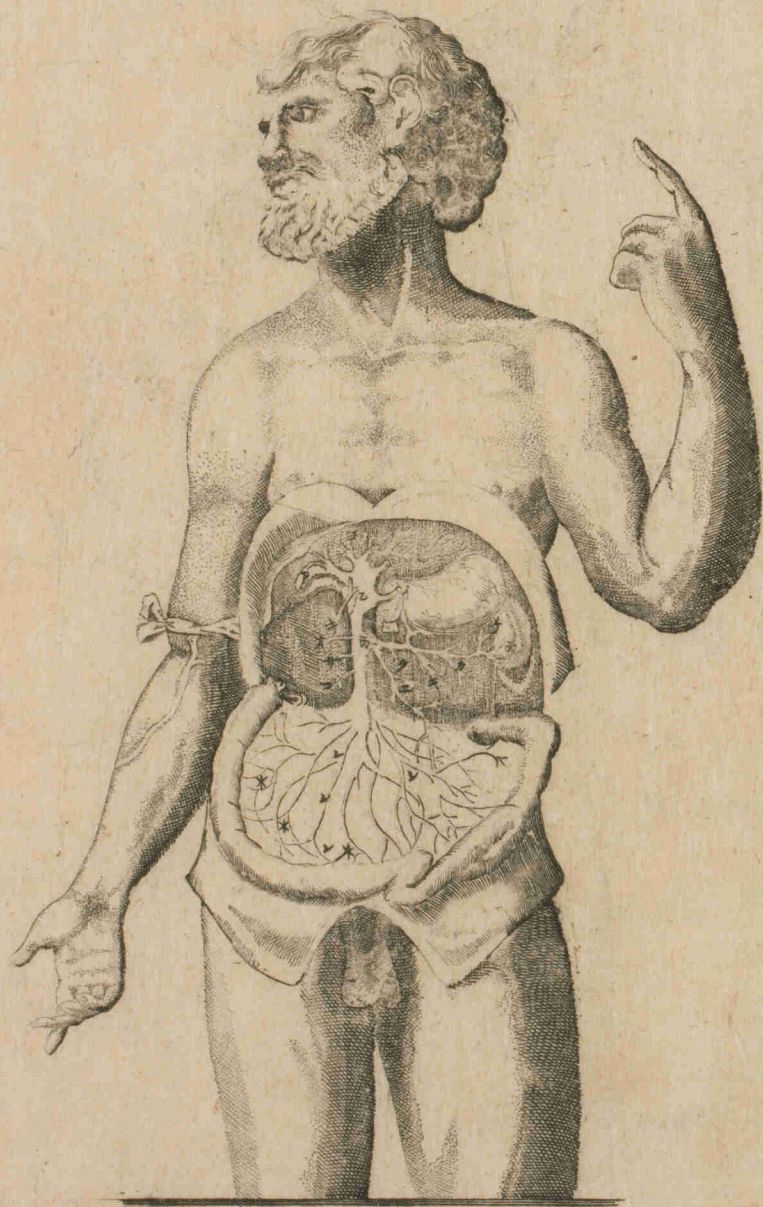

新製
門脉全圖

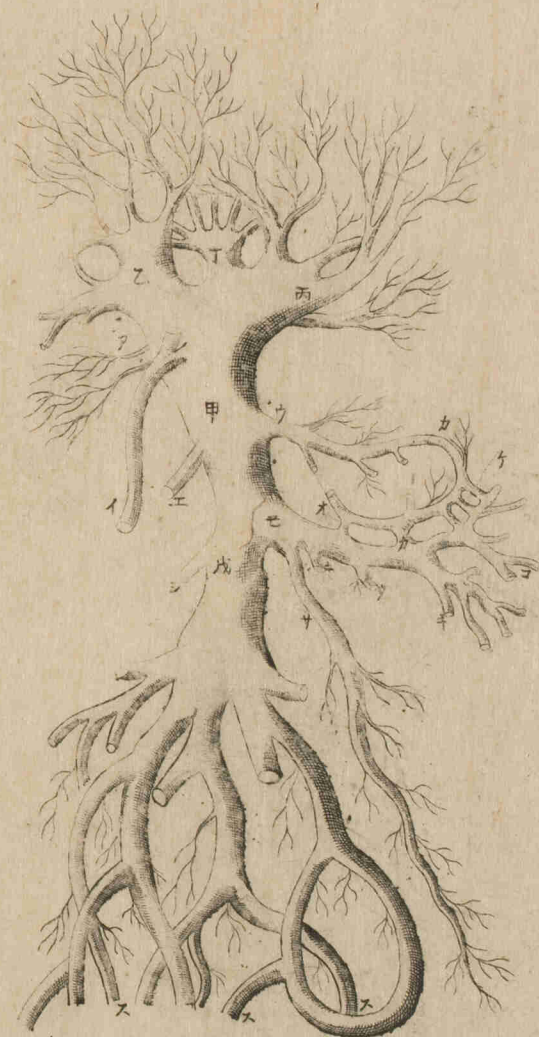

腹
篇圖

內護諸物



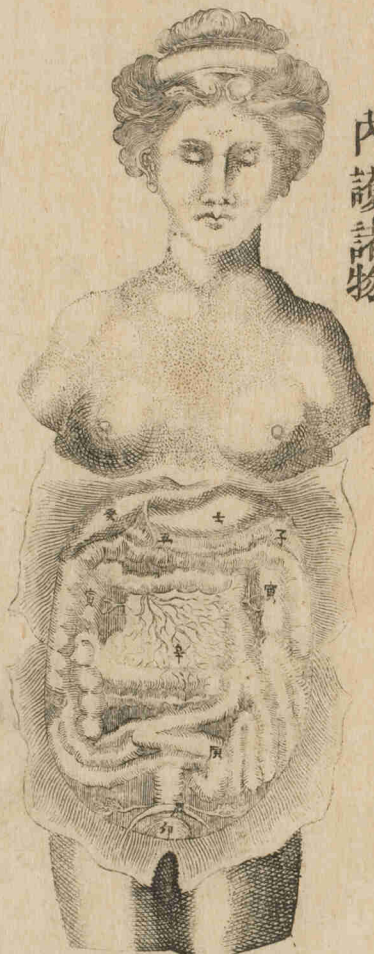

歇
總被及諸筋



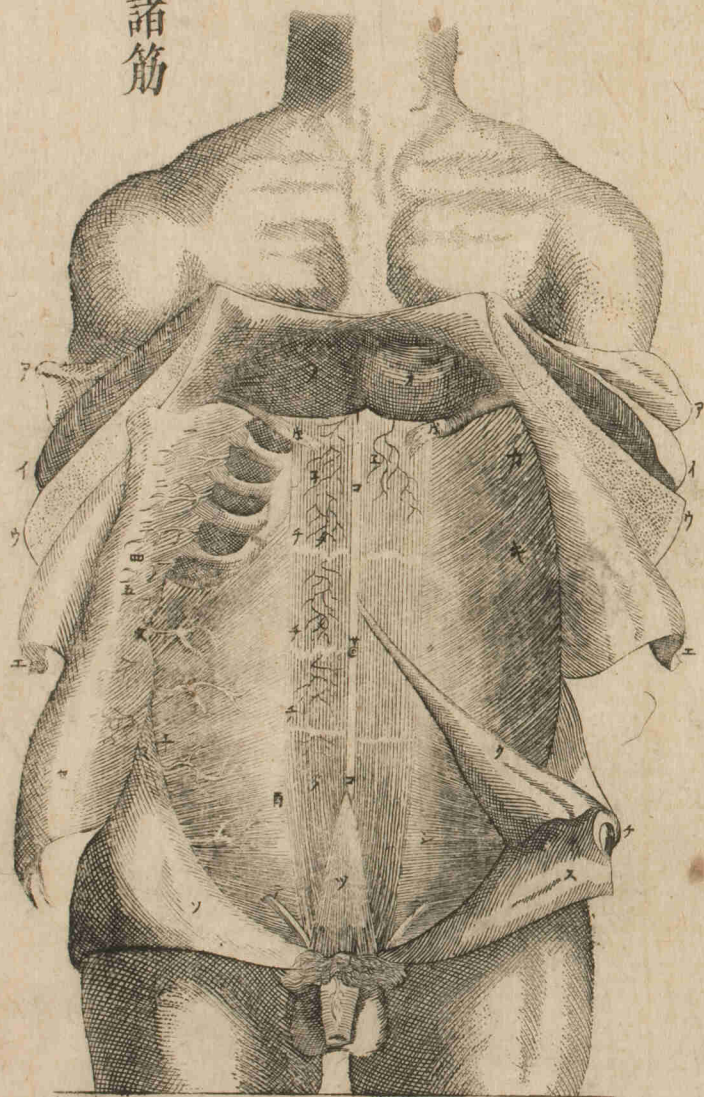

外衛諸物

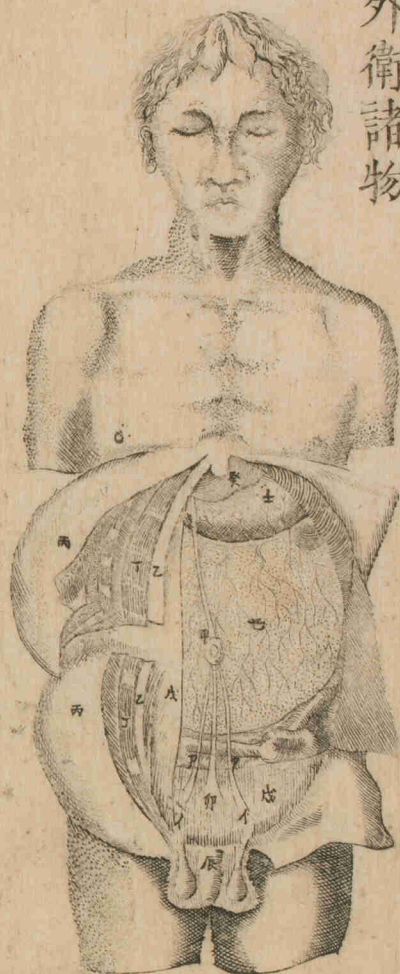

腹內諸器

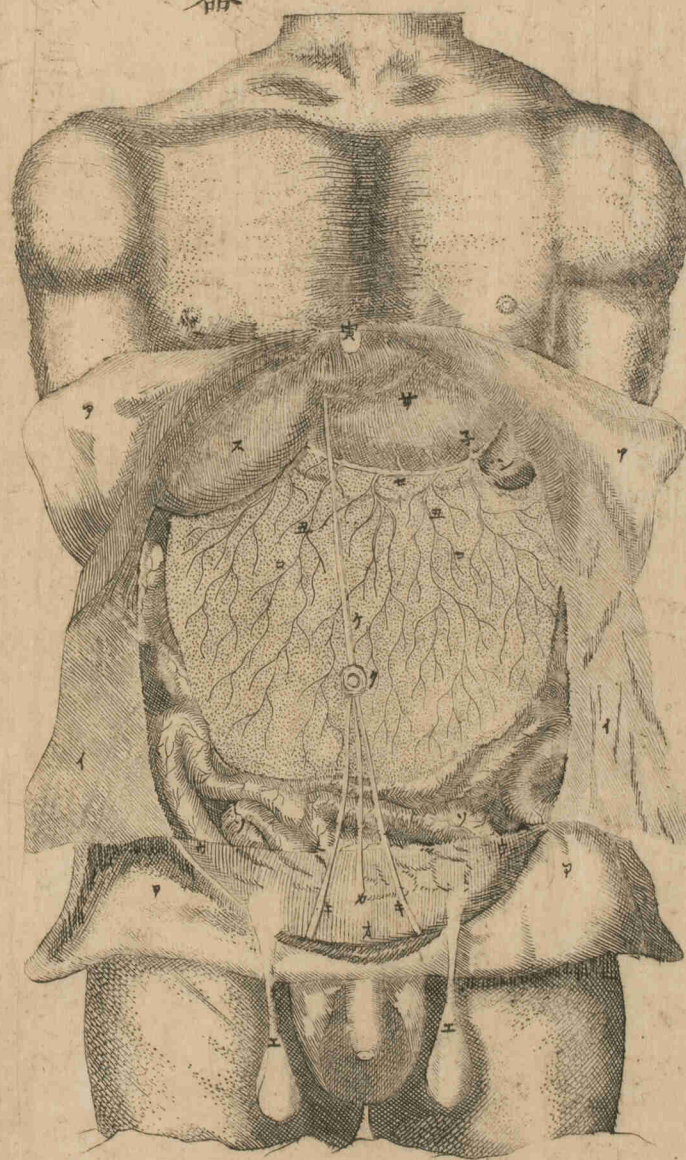

食道胃及二腸篇圖

全形



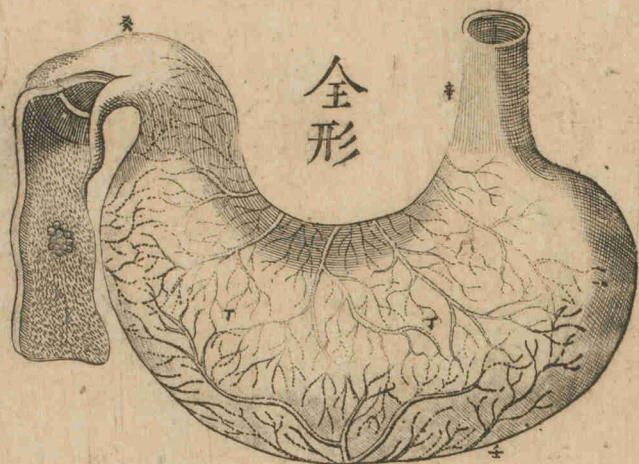

剝胃



開盲腸視拔烏非泥斯障膜



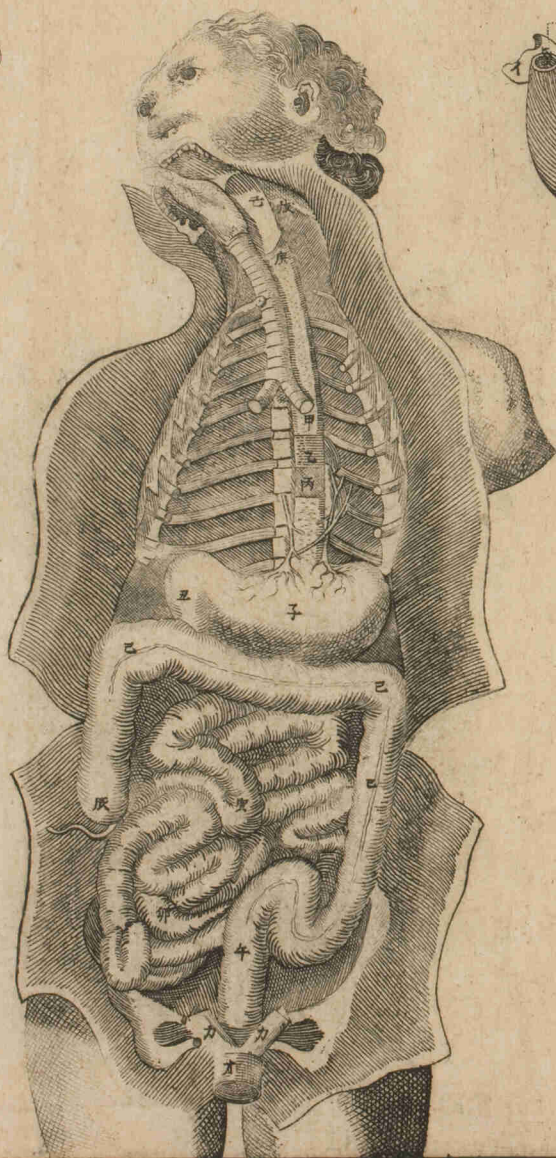

腸隔及乳糜諸道篇圖

改屈曲誤謬之處

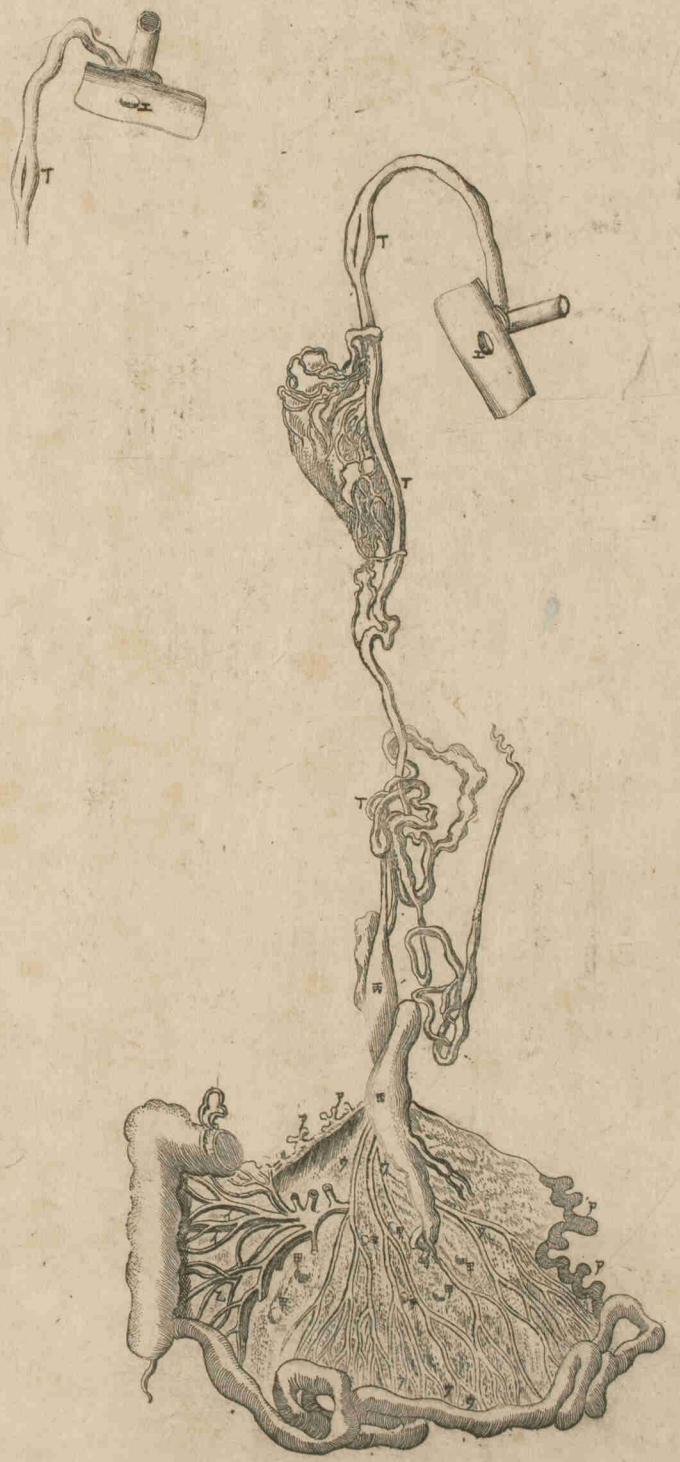

脾二篇圖

脾接屬諸部與膽管而其管通于十二指腸

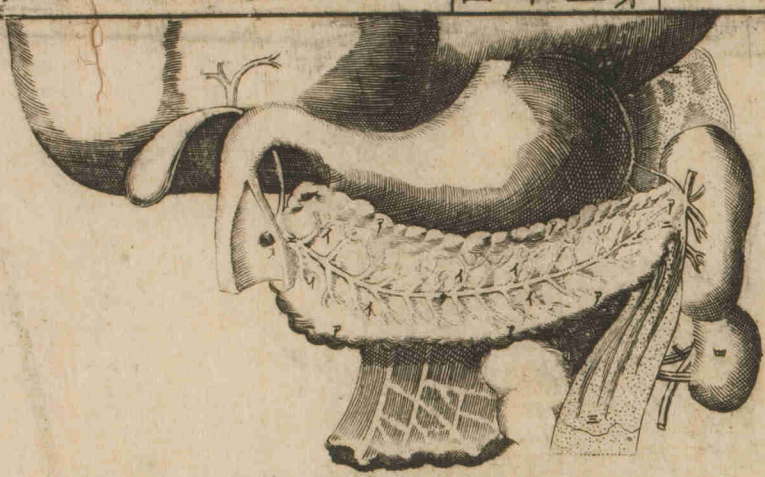

脾全形

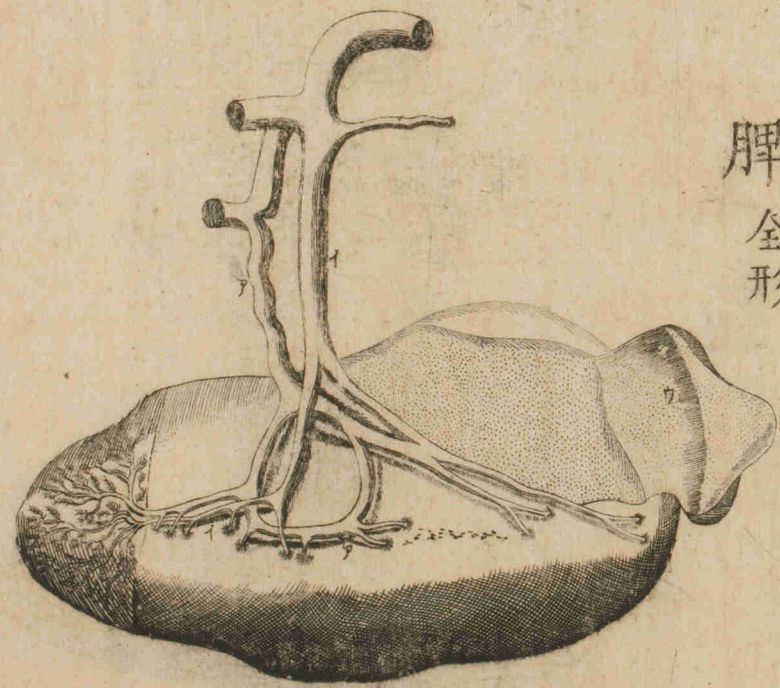

肝膽篇圖

肝全形



開膽示四膜

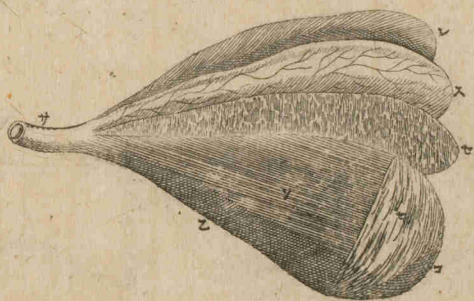

肝膽連續
剝膜視血
道及水脈



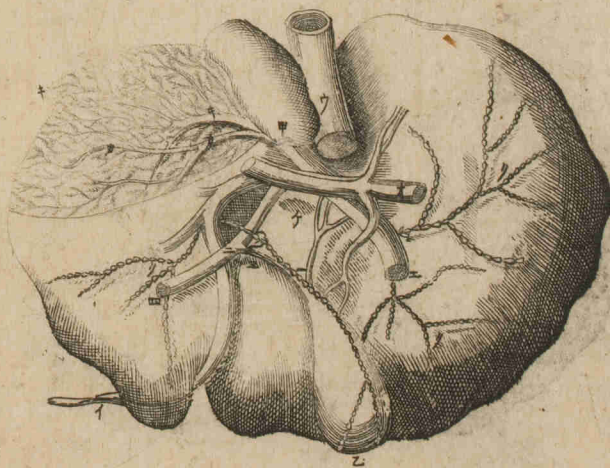

腎膀胱篇圖

腎全形



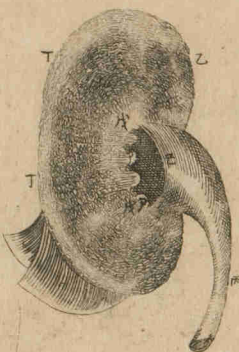

開陰莖視小水管



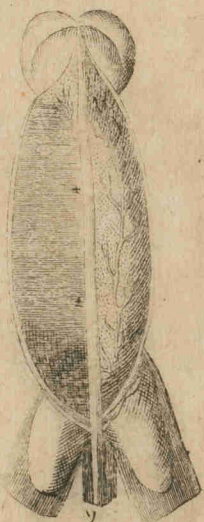

斷陰莖

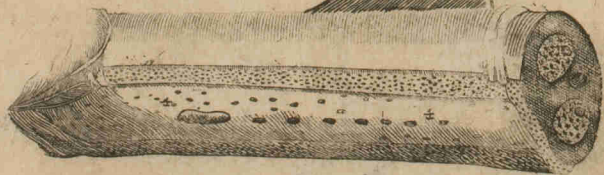

示膀胱子宮直腸連接



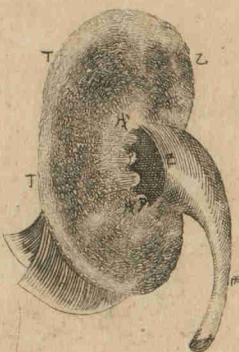

示腎膀胱連係

原圖陰頭具全形
今省略以避不典



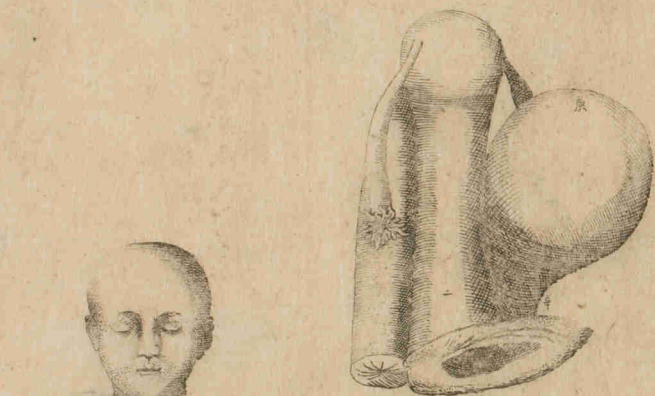

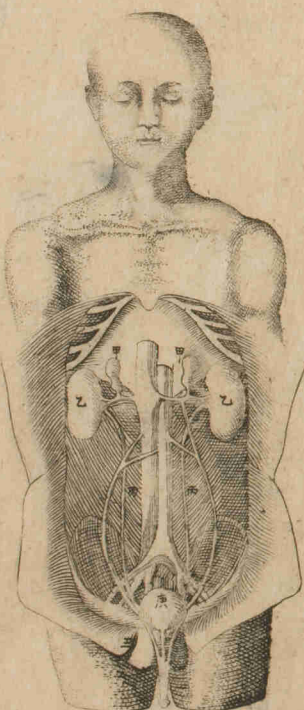

示膀胱陰莖直腸連接

